

# 両側乳がん

- 症例 : 74歳 女性
- 主訴 : 右乳房のしこり

# MMG



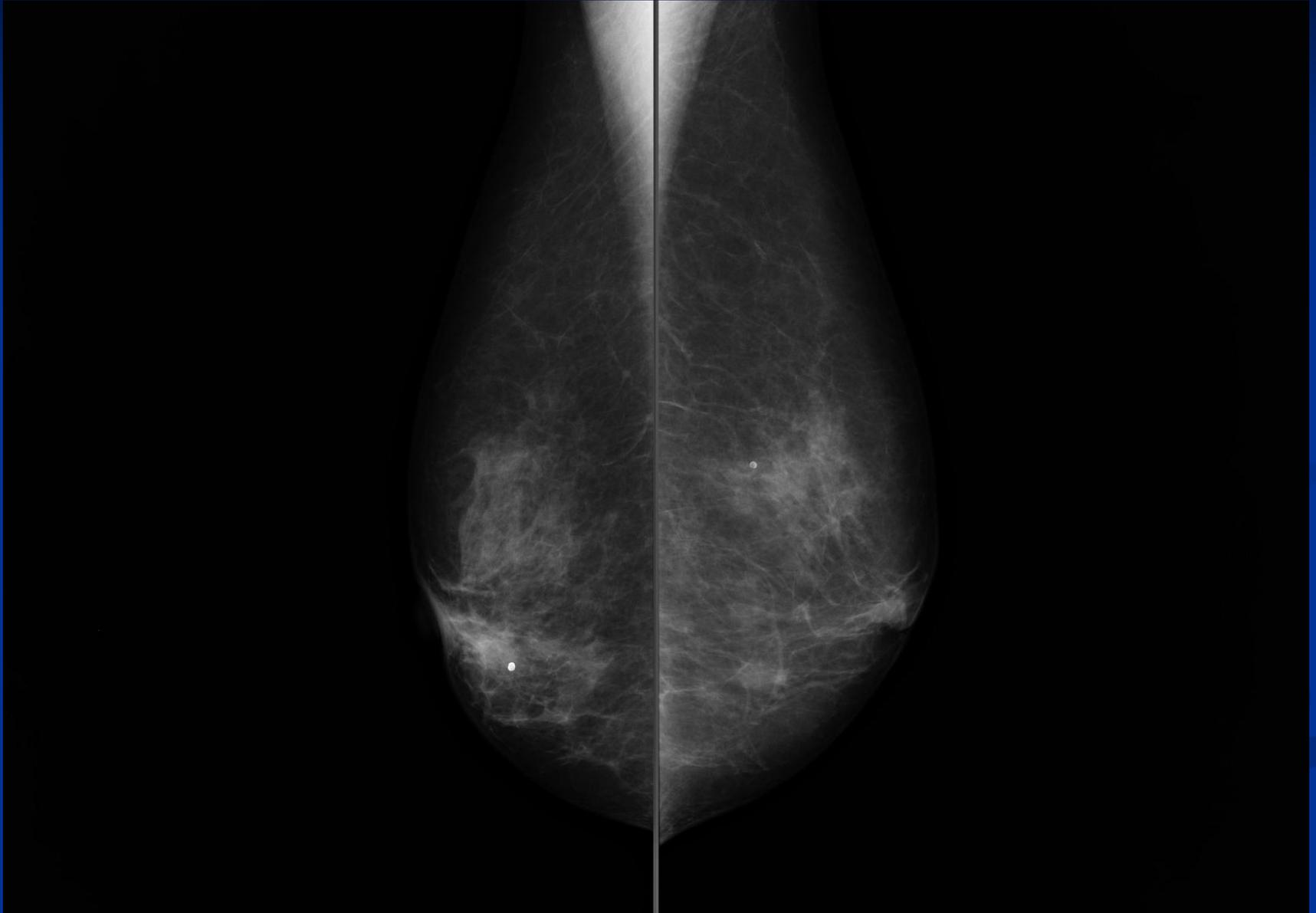

# 病変 1



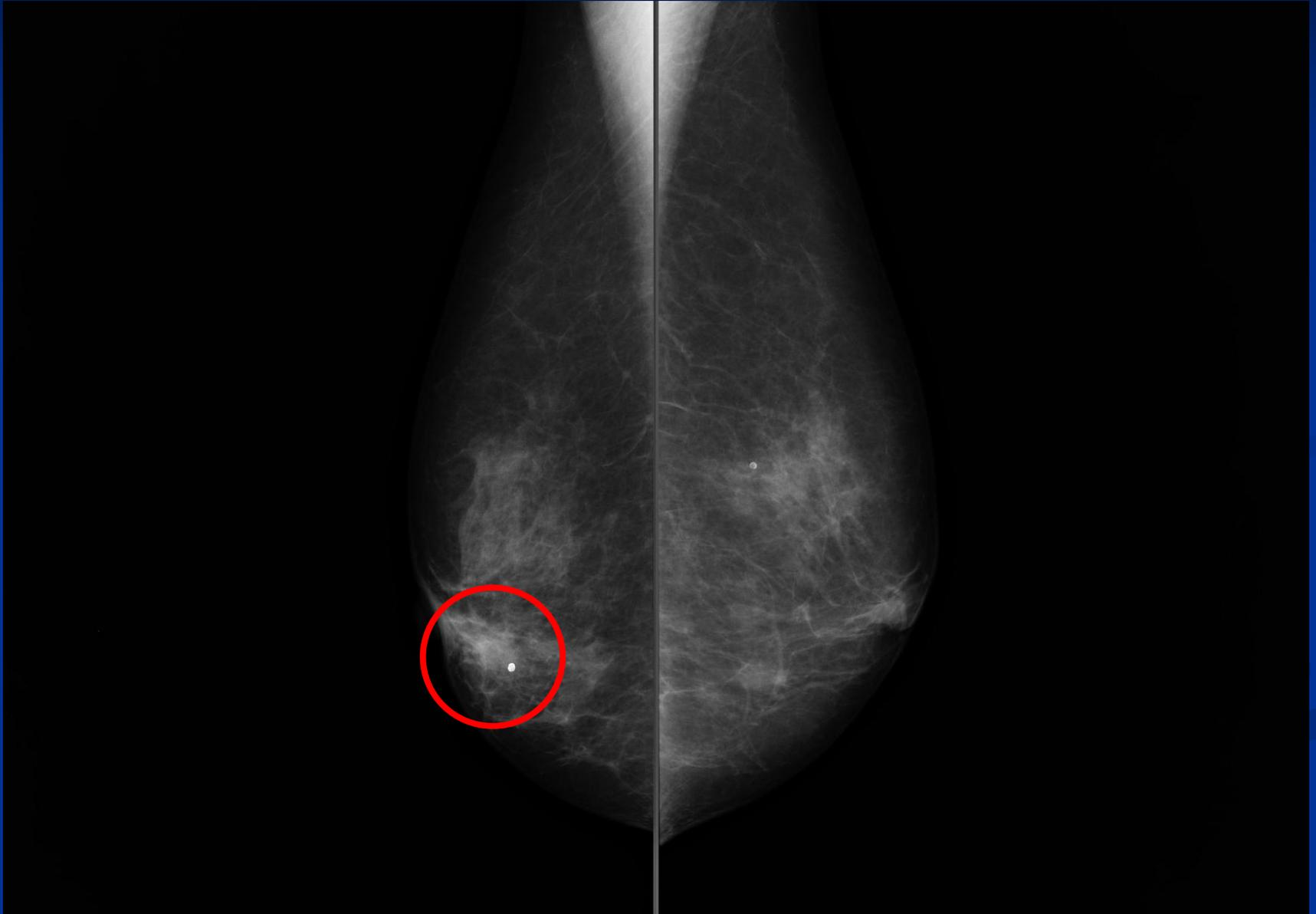

# 乳房超音波



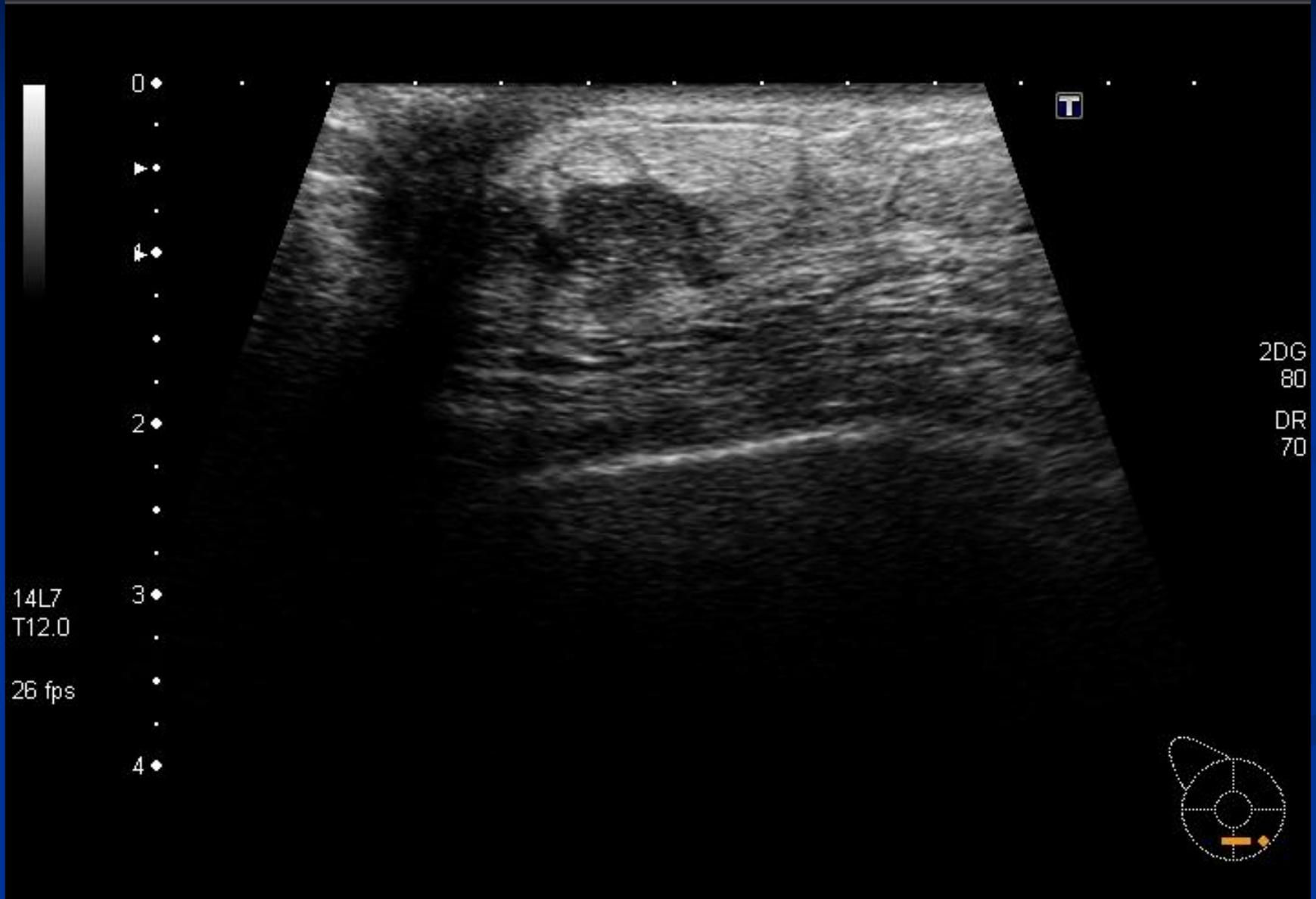

# MRI



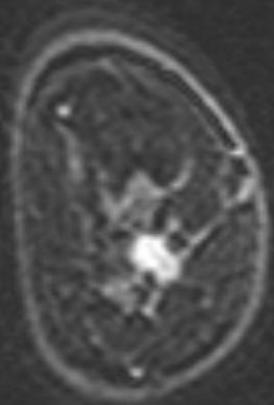

**T1W1 Gd+**



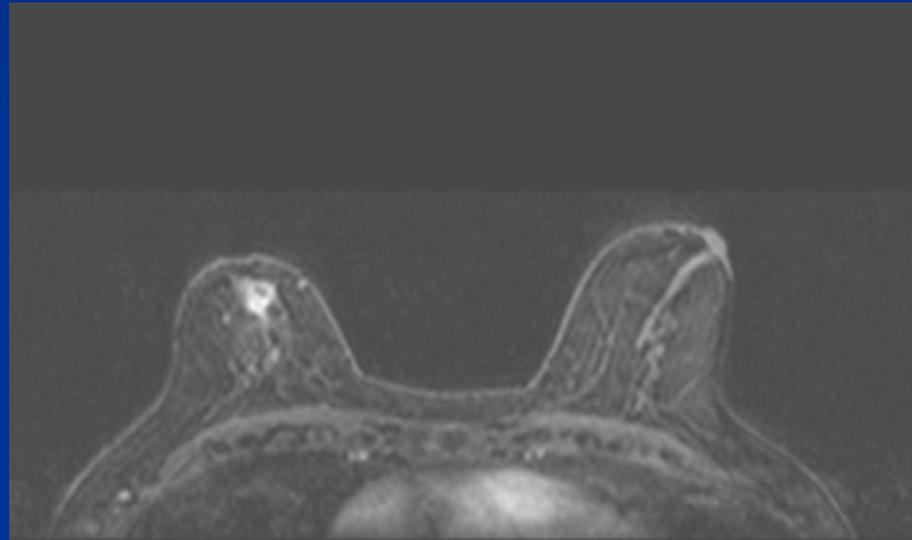

**T1W1 Gd+**

# ダイナミックカーブ

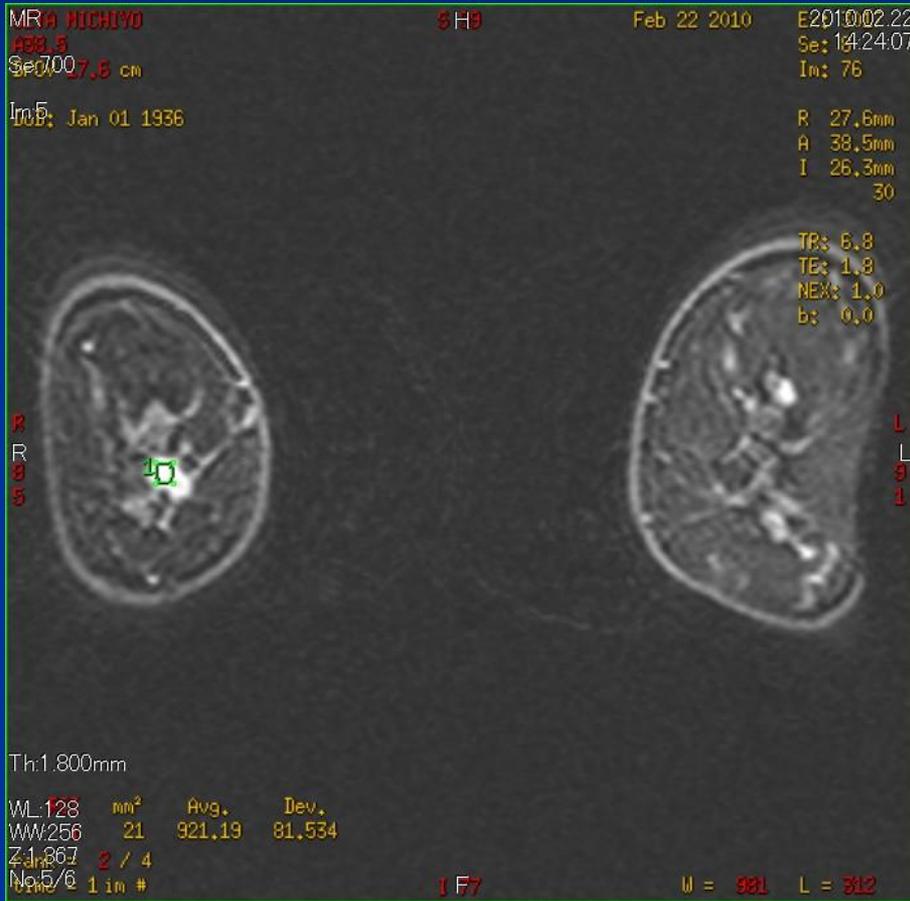

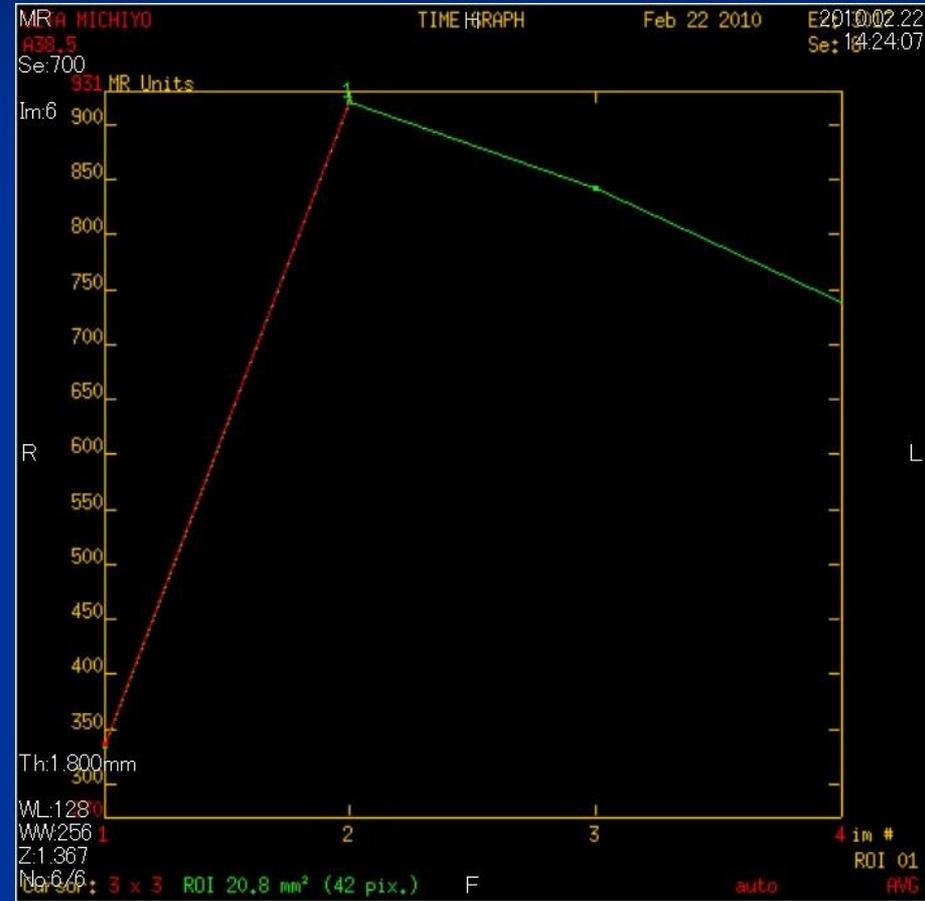

Rapid-washout パターン

# 拡散強調画像



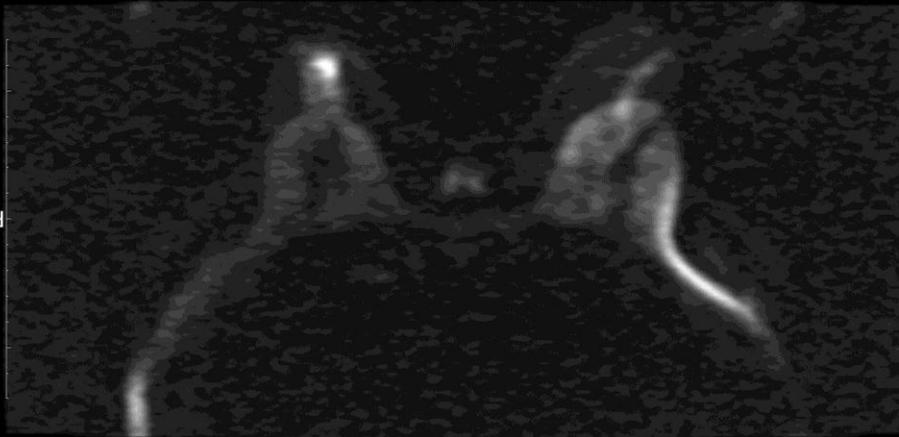

DWI

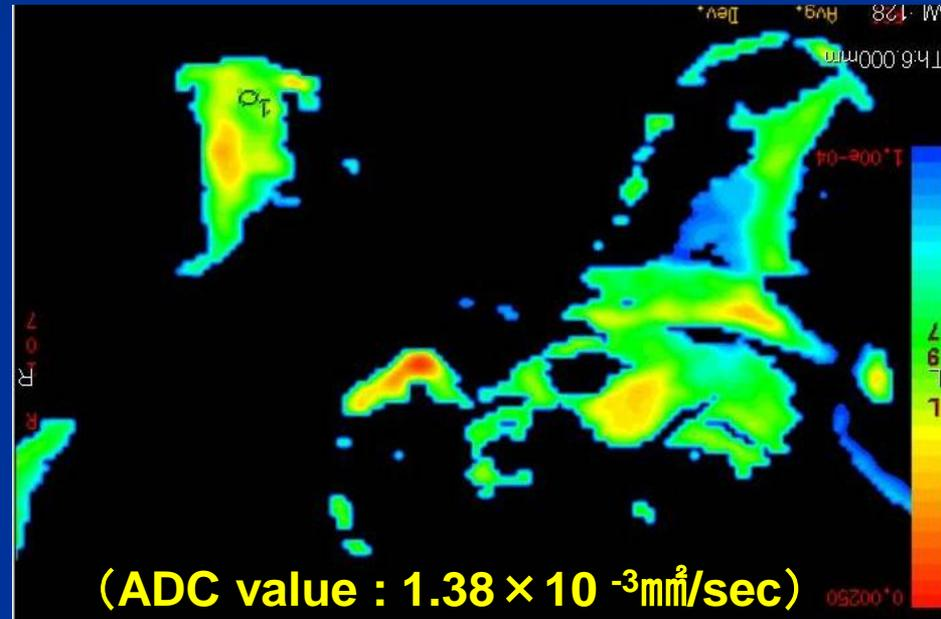

ADC map

# 病理診斷

- 浸潤性乳管癌, 硬癌, g , nuclear grade 1, ER 90%, PgR 70%, HER2 (-), SLN(-)

# 病変 2



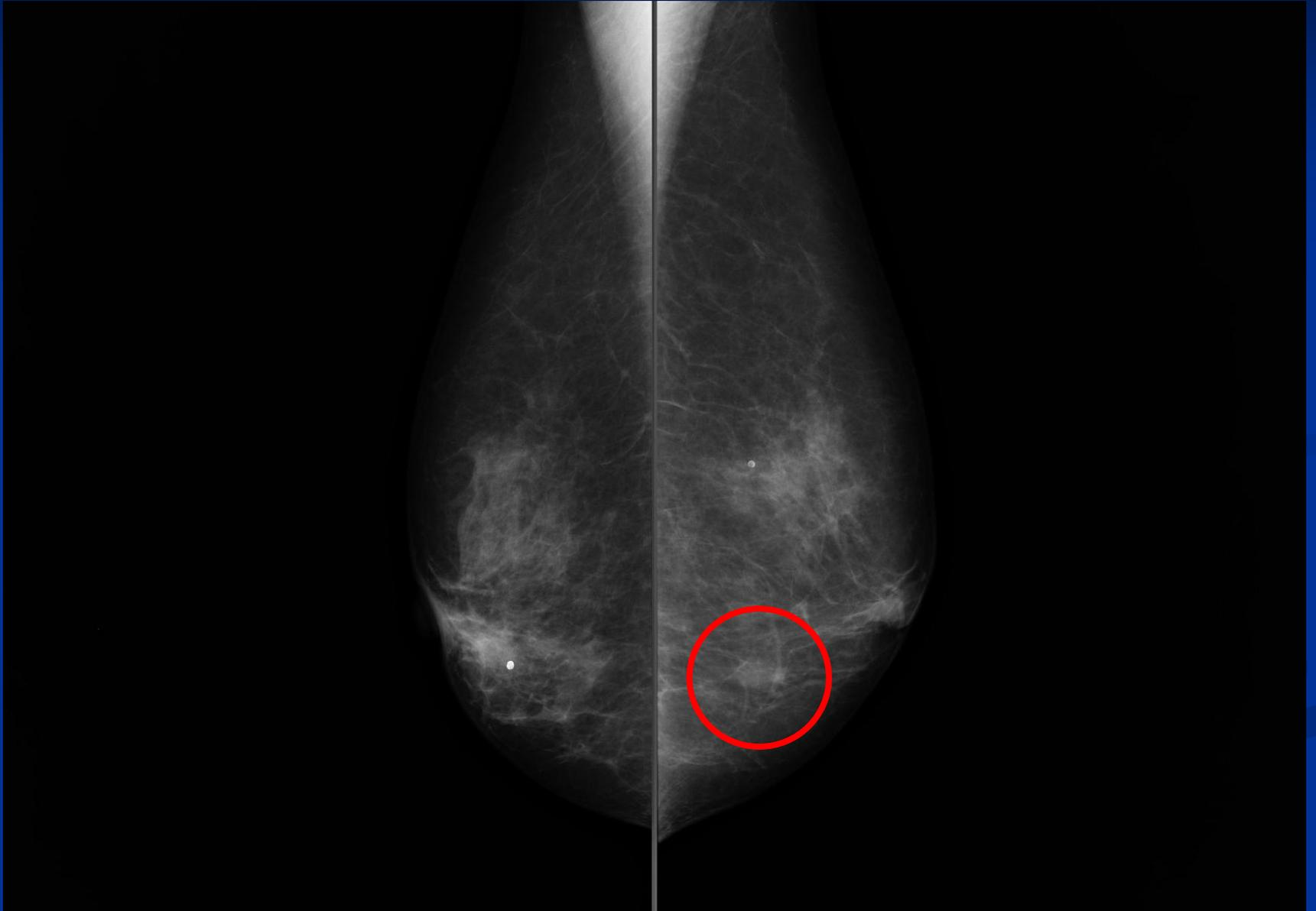

# MRI

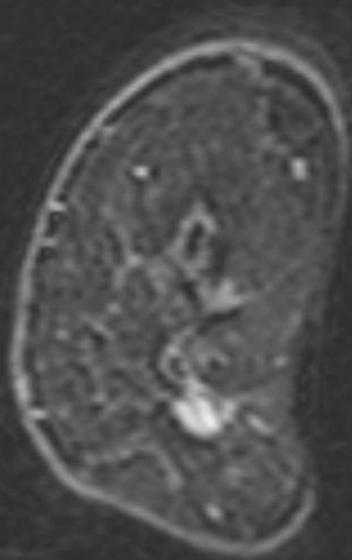

**T1W1 Gd+**



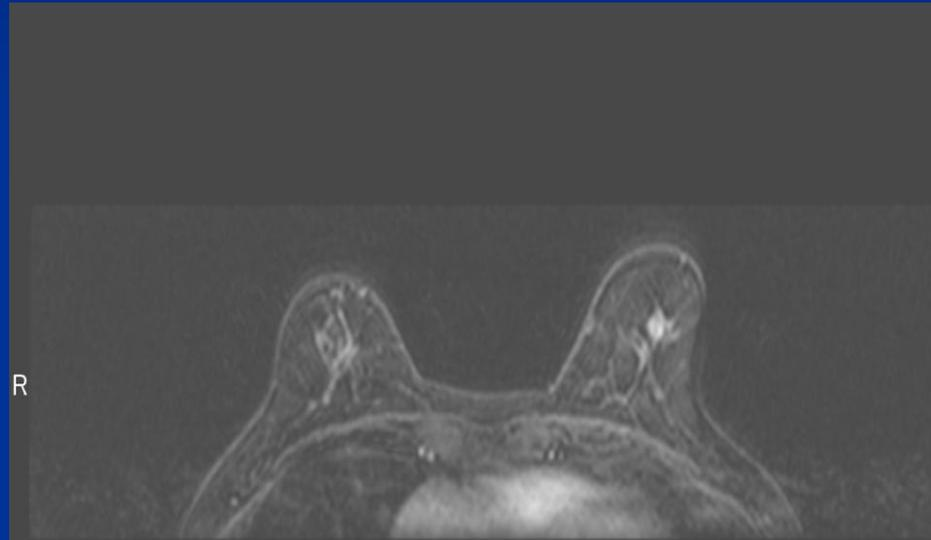

**T1W1 Gd+**

# ダイナミックカーブ

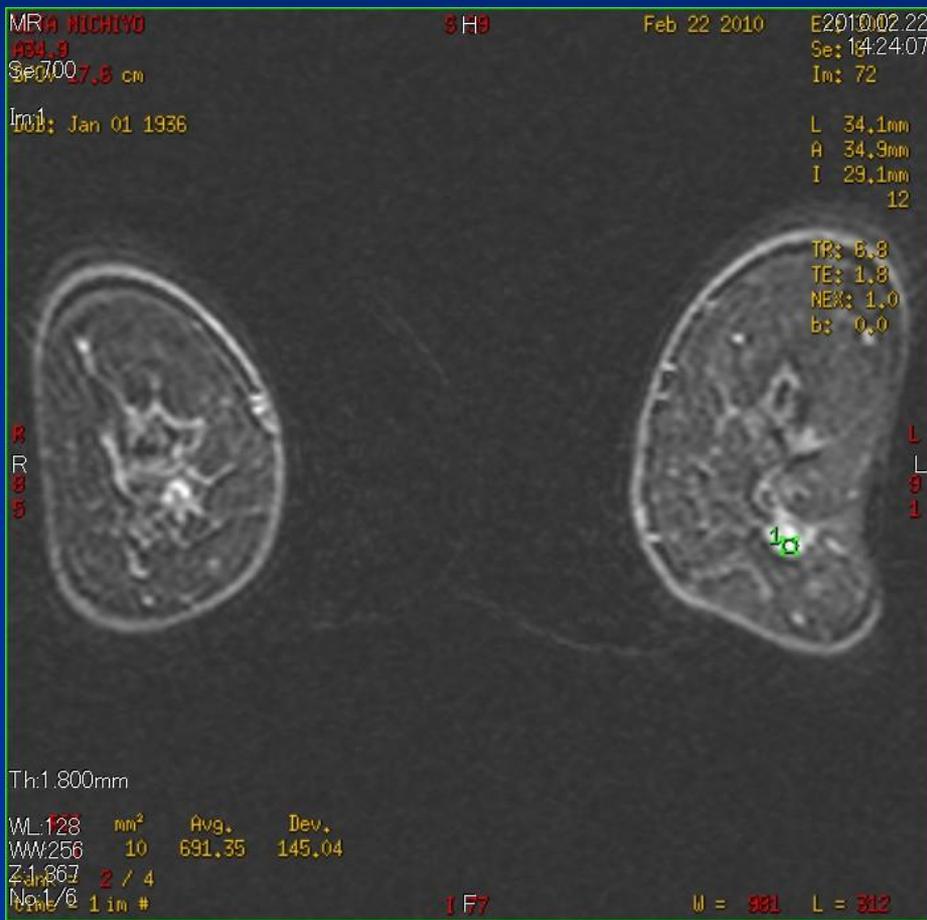

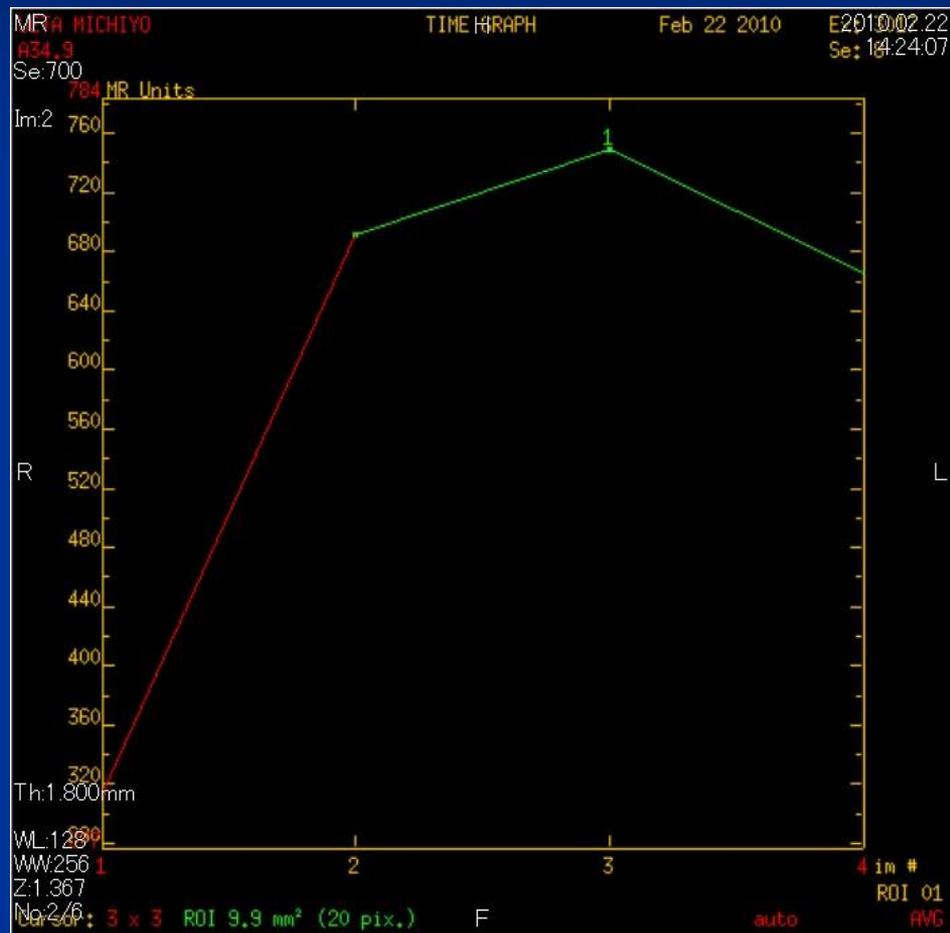

Rapid-washout パターン

# 拡散強調画像



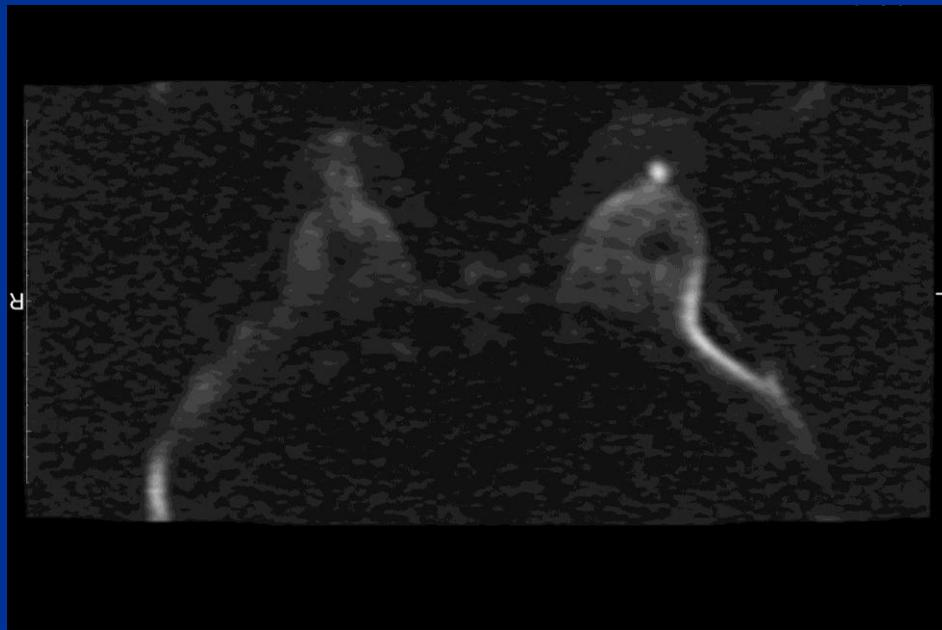

DWI



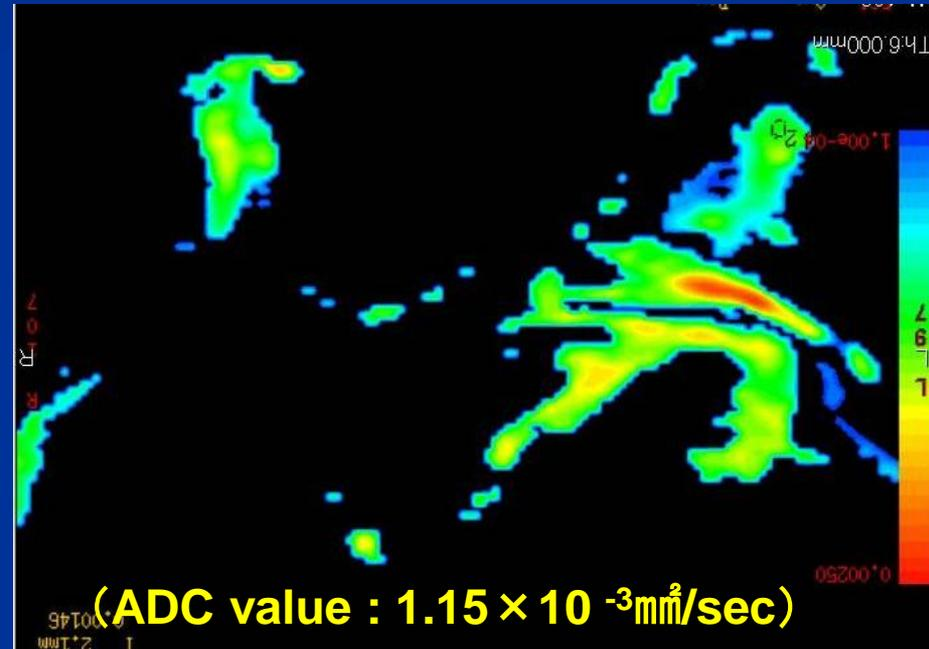

ADC map

# Second look US



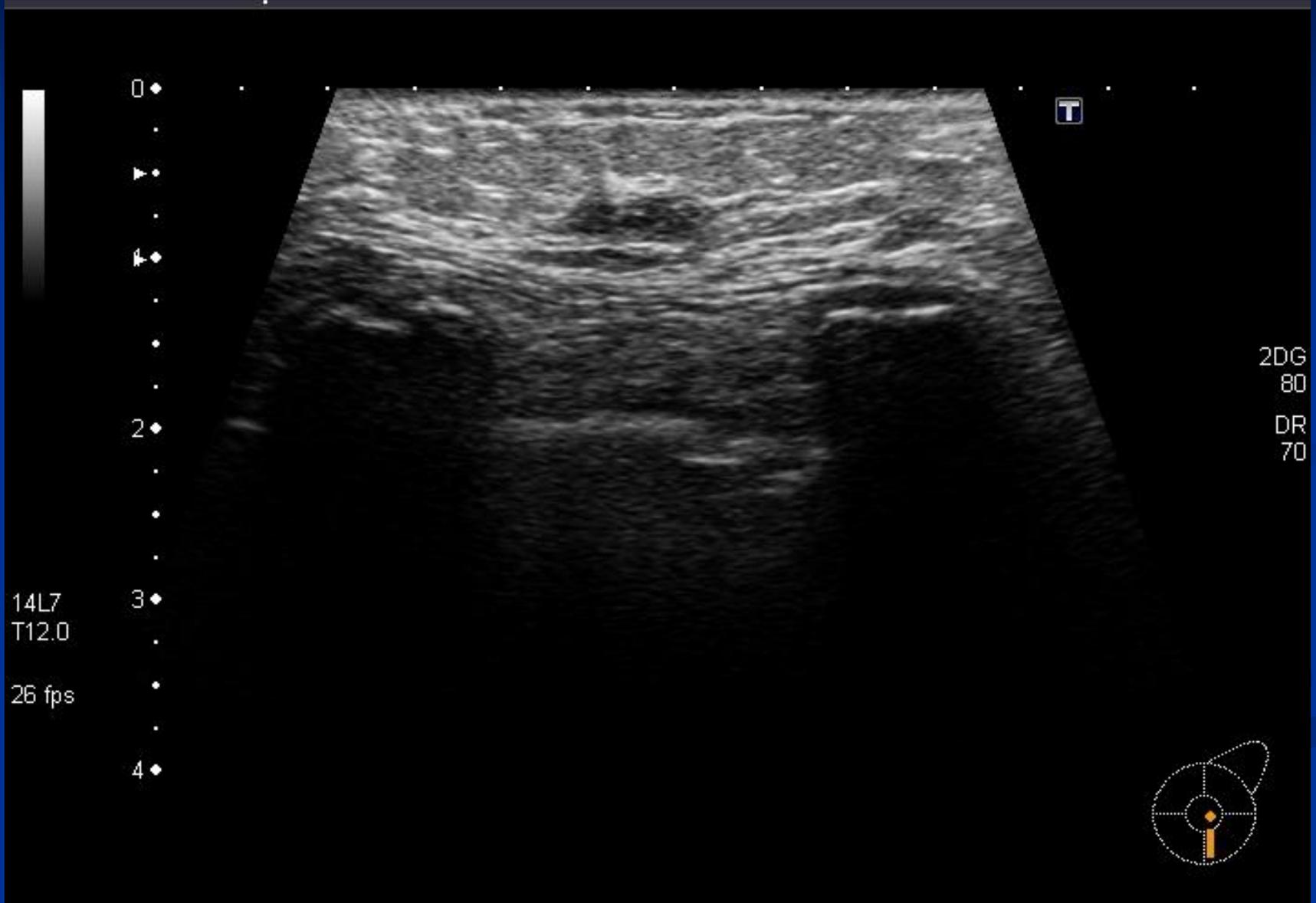

# 病理診斷

- 非浸潤性乳管癌, g, comedo(-), Nuclear grade 1

# 病変 3

左C領域 (MRI-detected lesion)



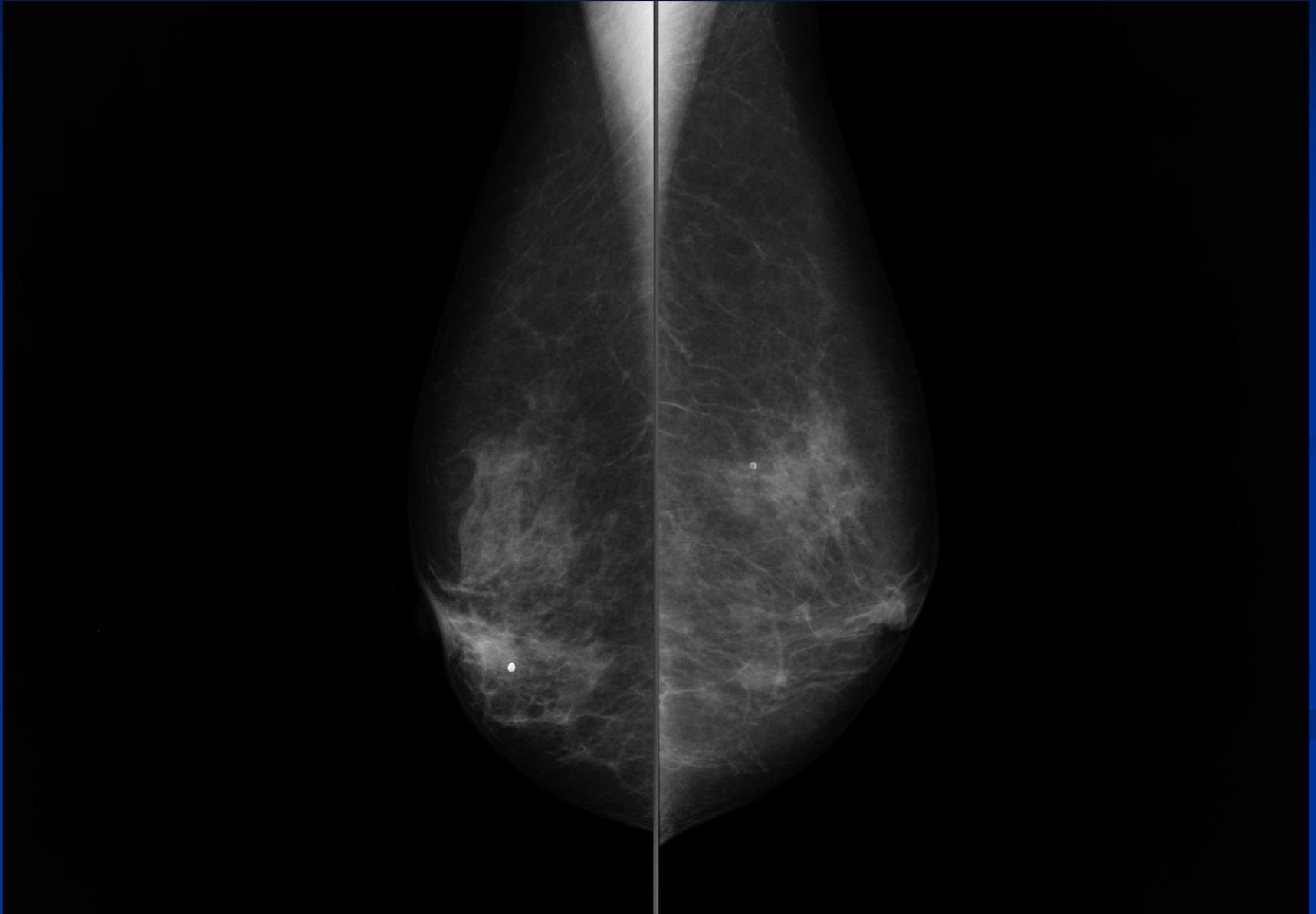

# MRI



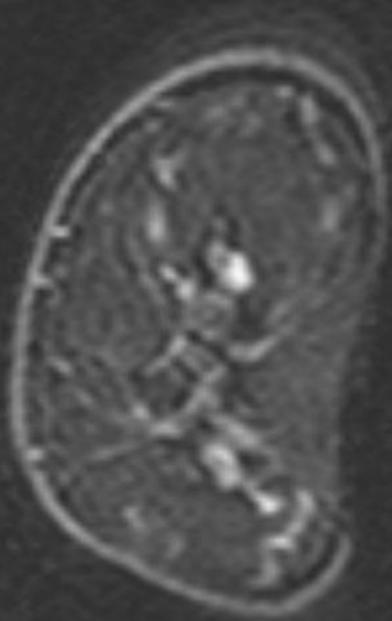

**T1W1 Gd+**



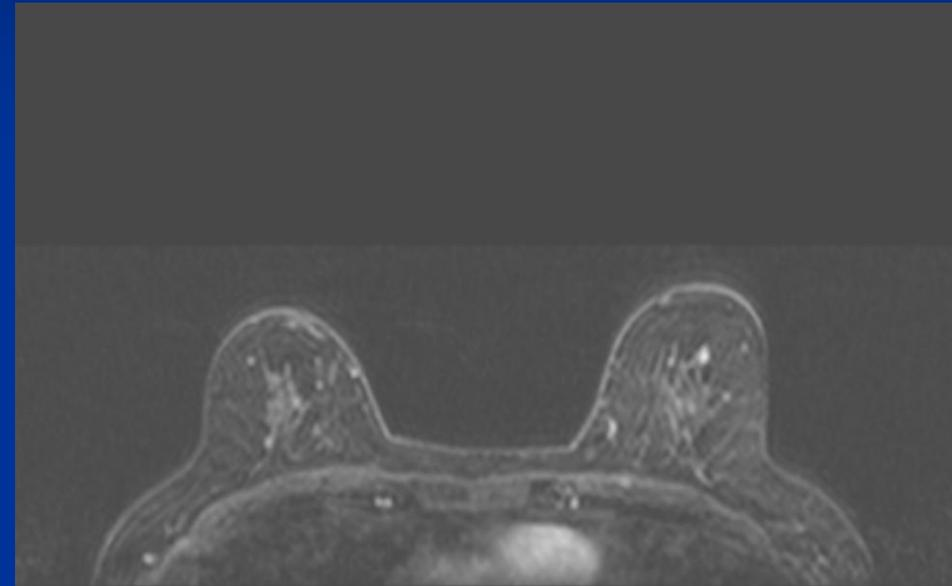

**T1W1 Gd+**

# MRI ダイナミックカーブ

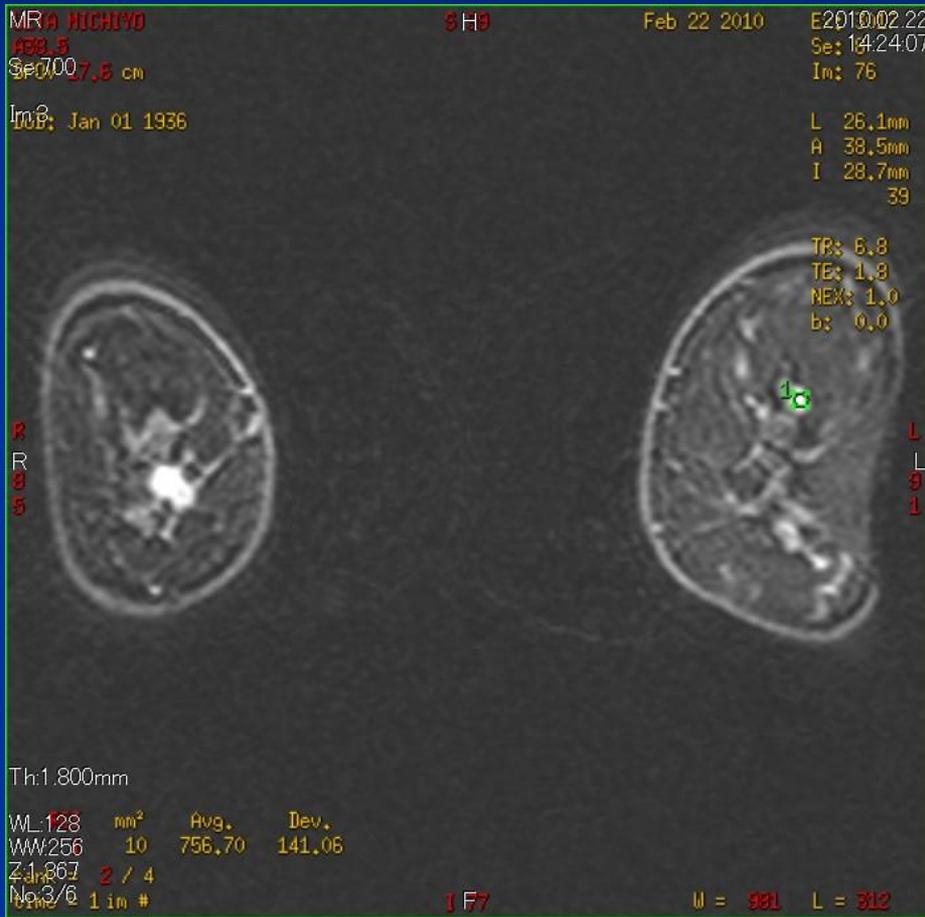

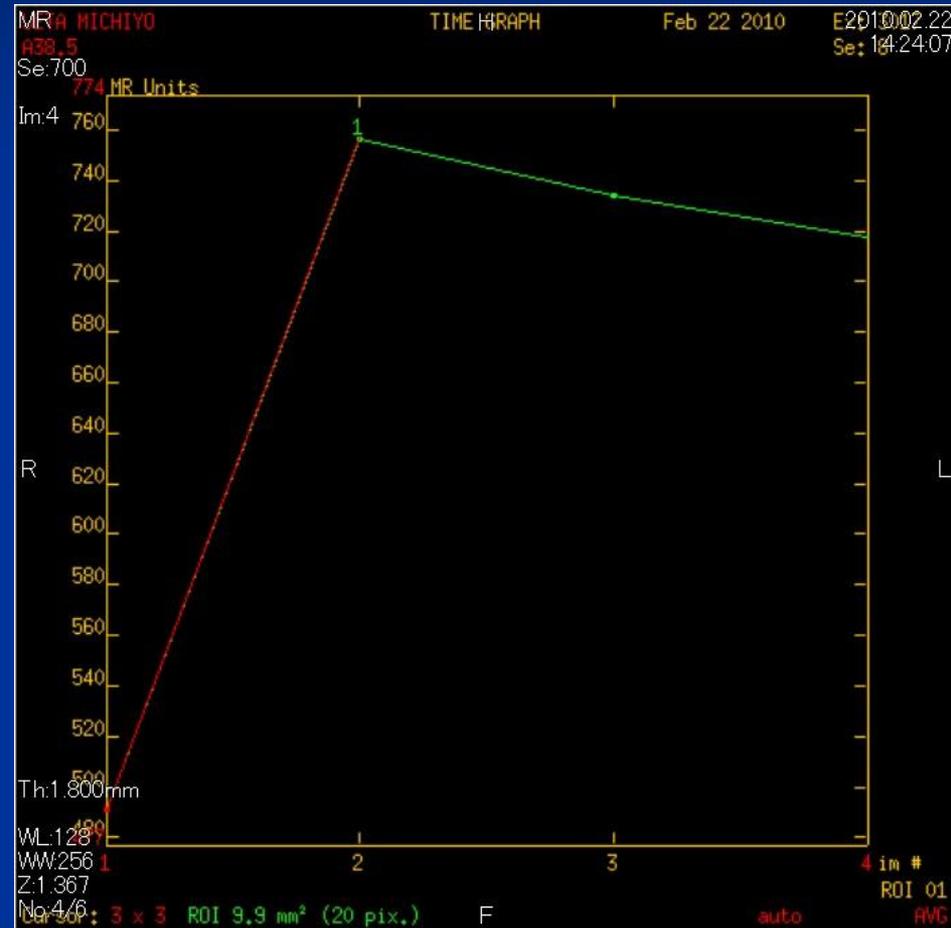

Rapid-washout パターン

# 拡散強調画像

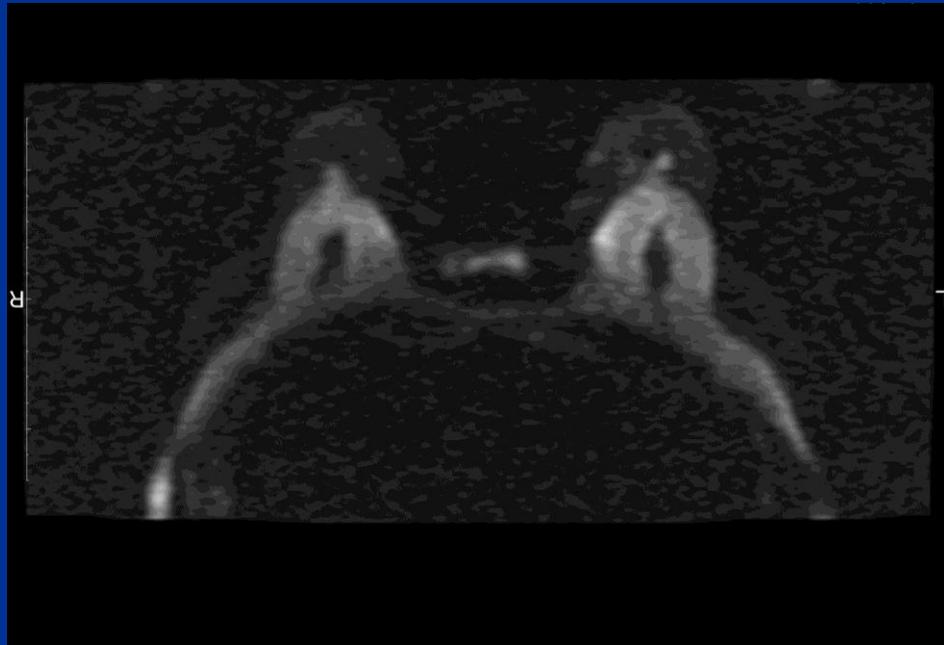

DWI



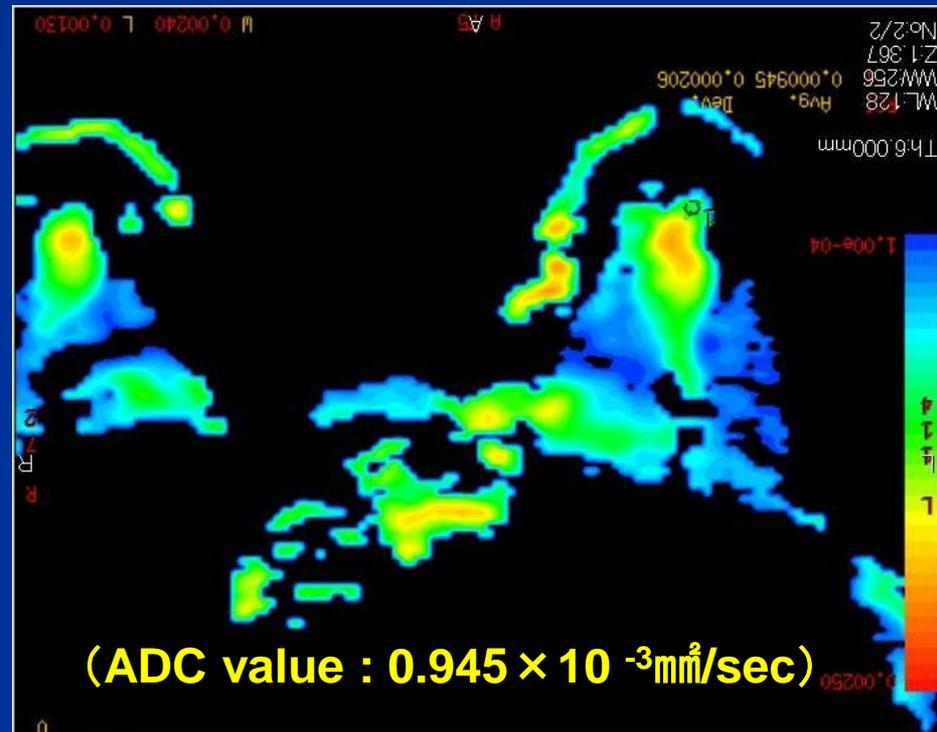

ADC map

# Second look US



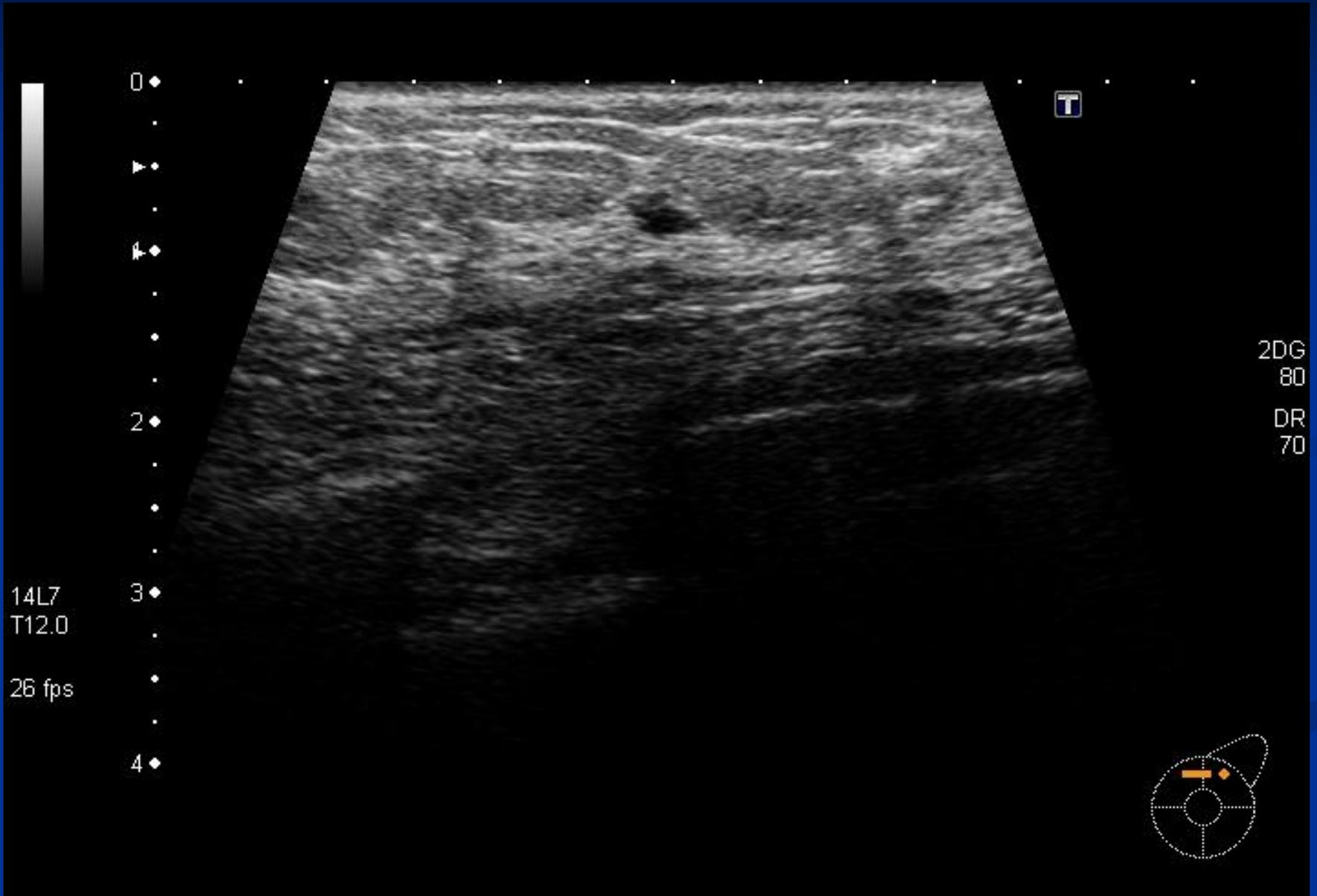

# 病理診断

- 悪性所見なし