検診発見乳がん

■ 症例 : 59歳 女性

■ 主訴 : 検診にて異常を指摘

MMG



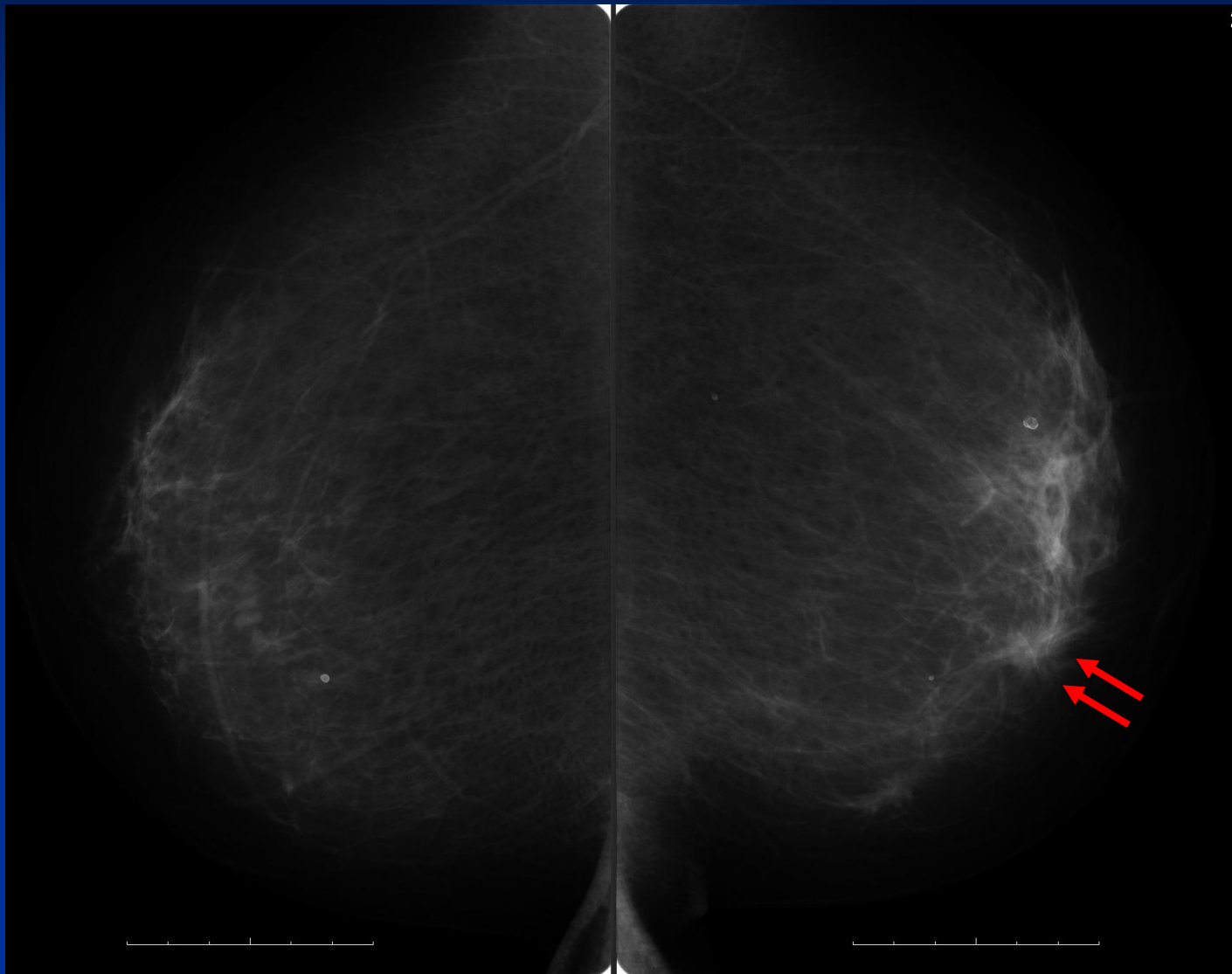

乳房超音波検査



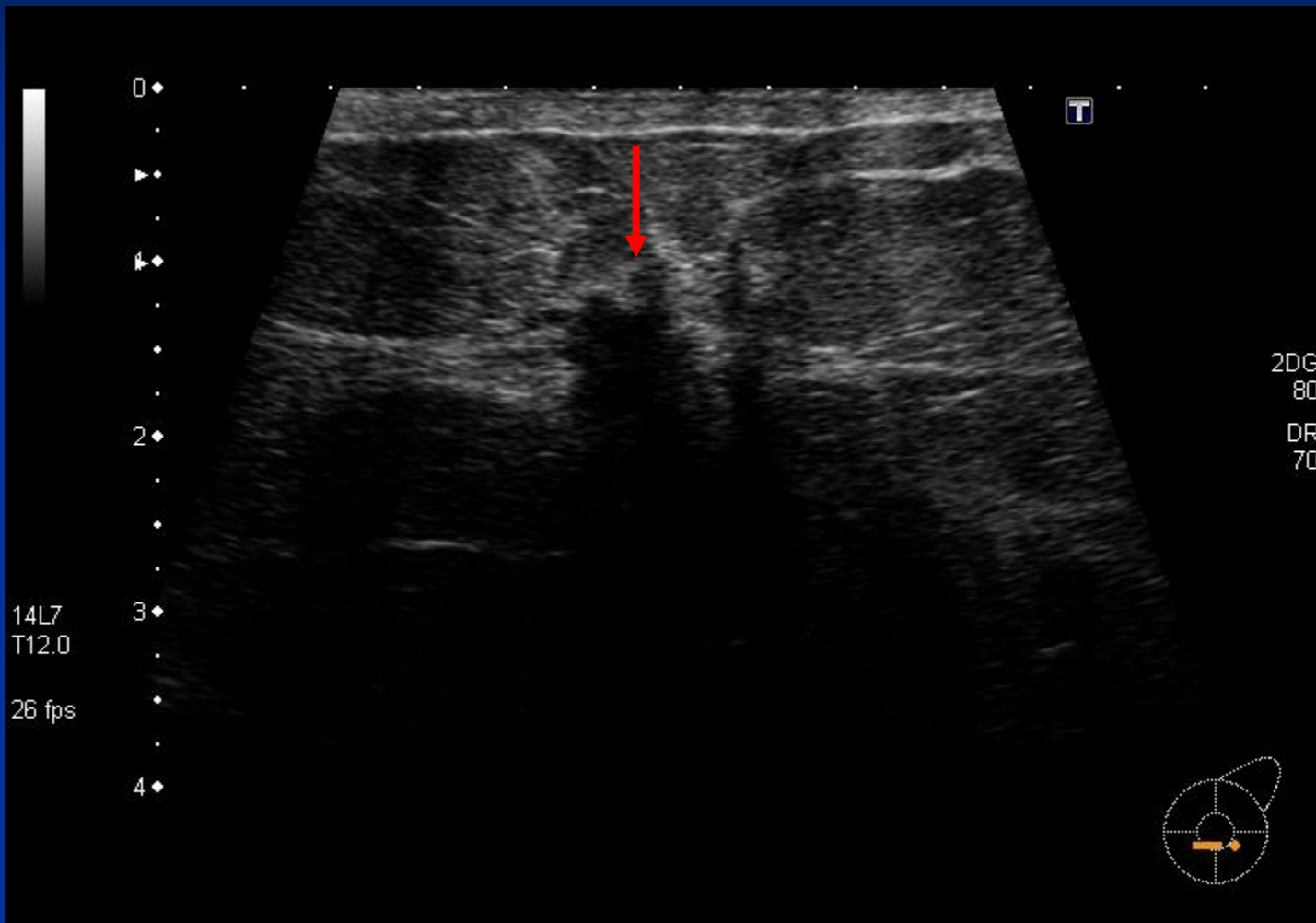

乳房MRI



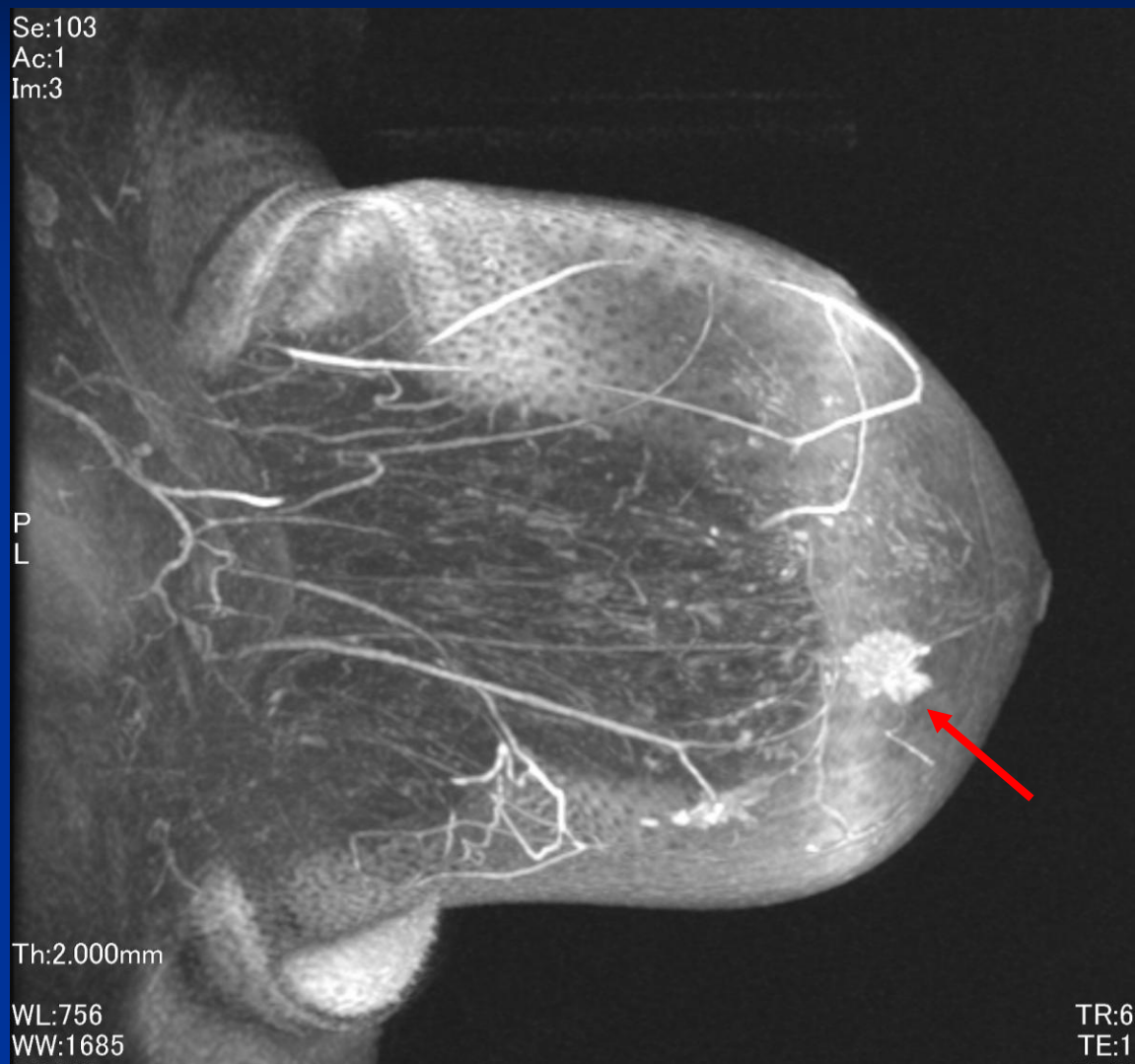

T1W1 Gd+

ダイナミックカーブ

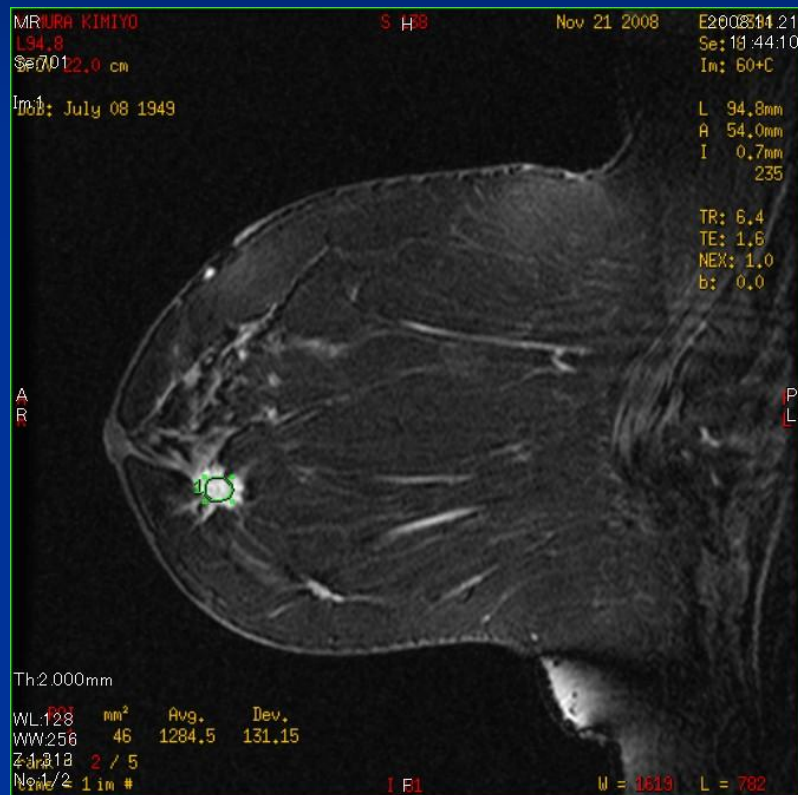

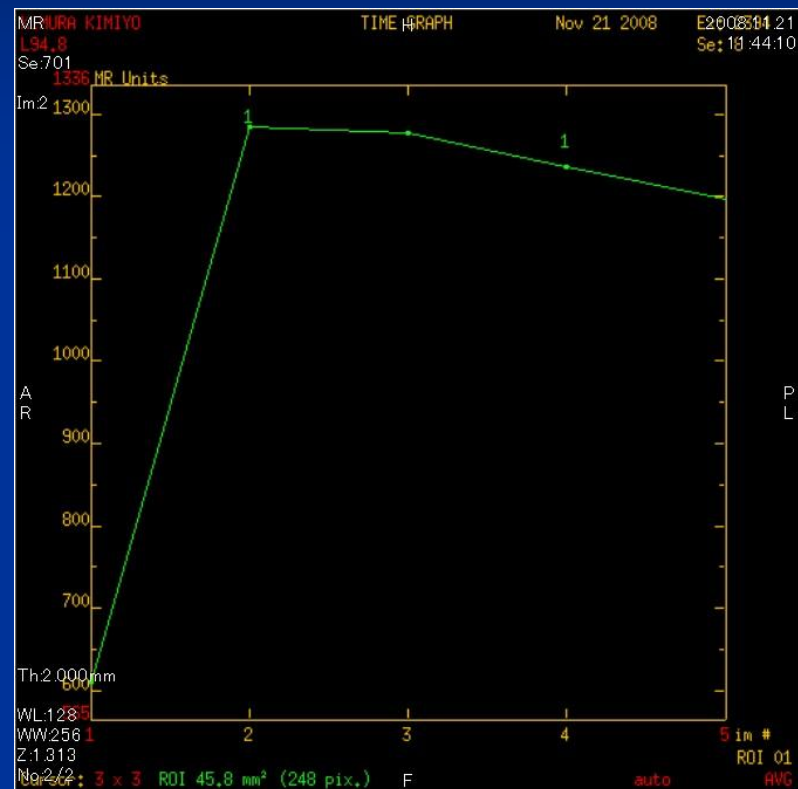

Rapid-washout パターン

拡散強調画像

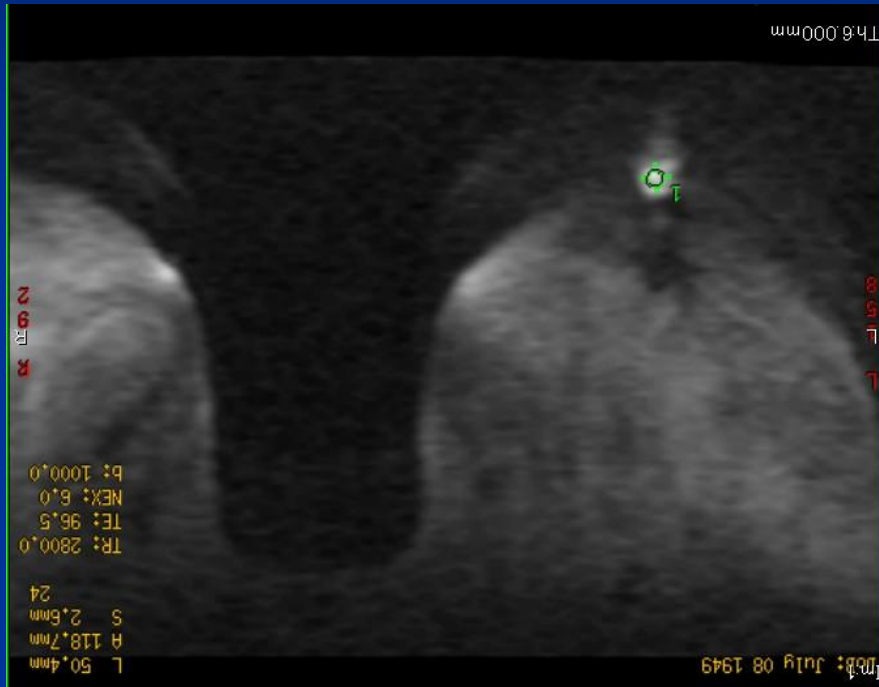

DWI

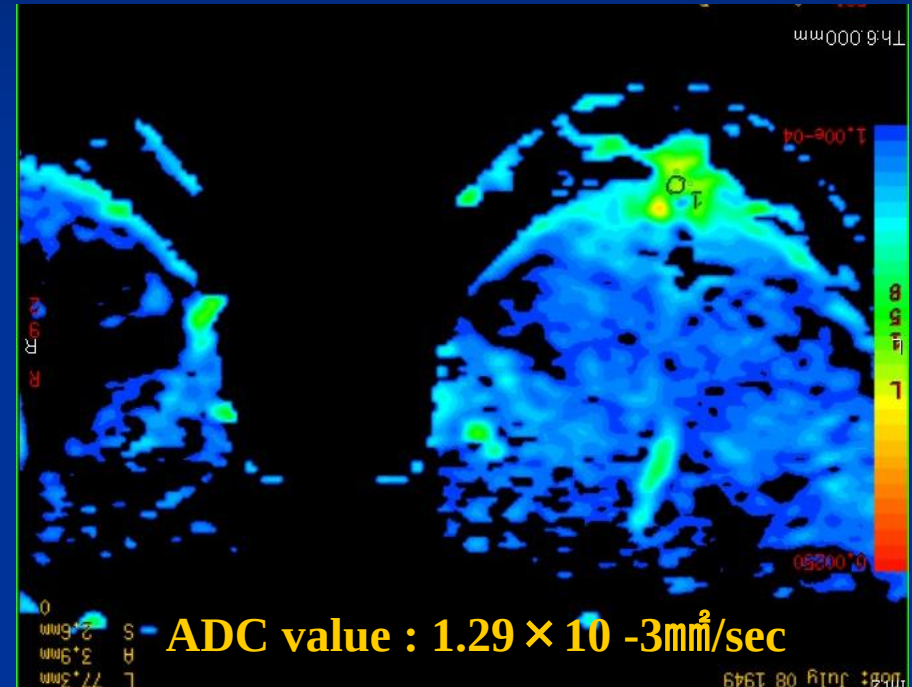

ADC map

多発病変



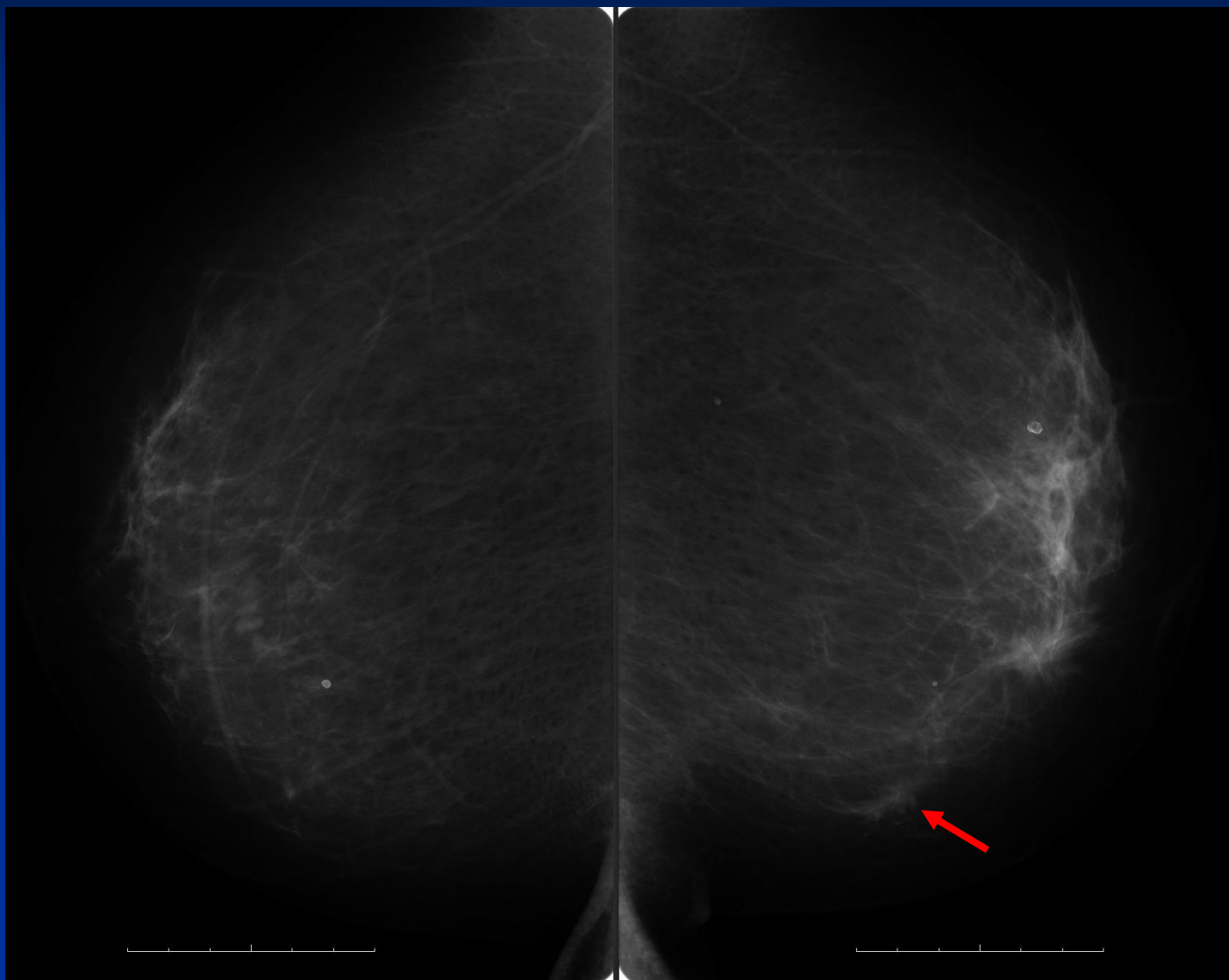

乳房超音波検査

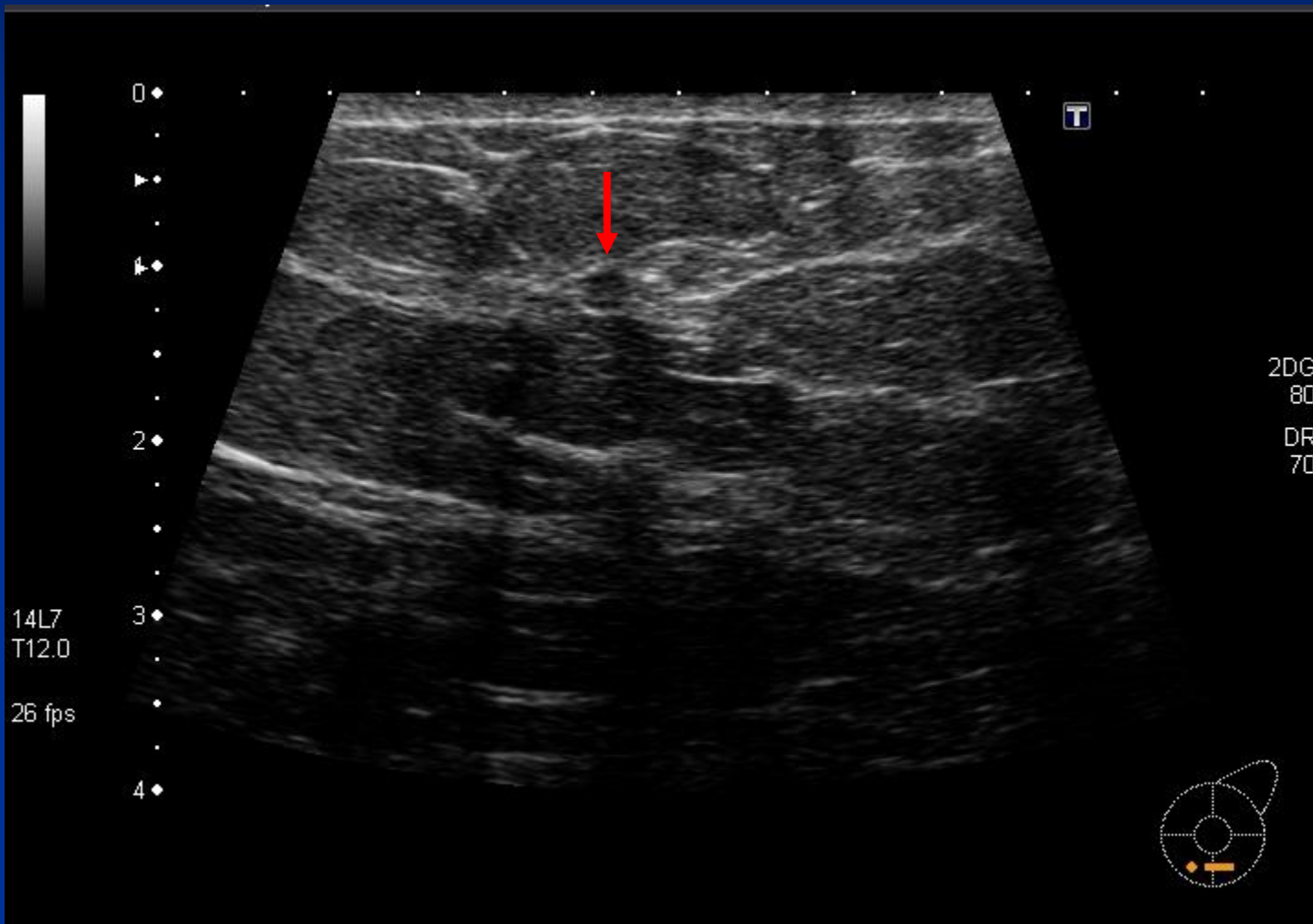

乳房MRI

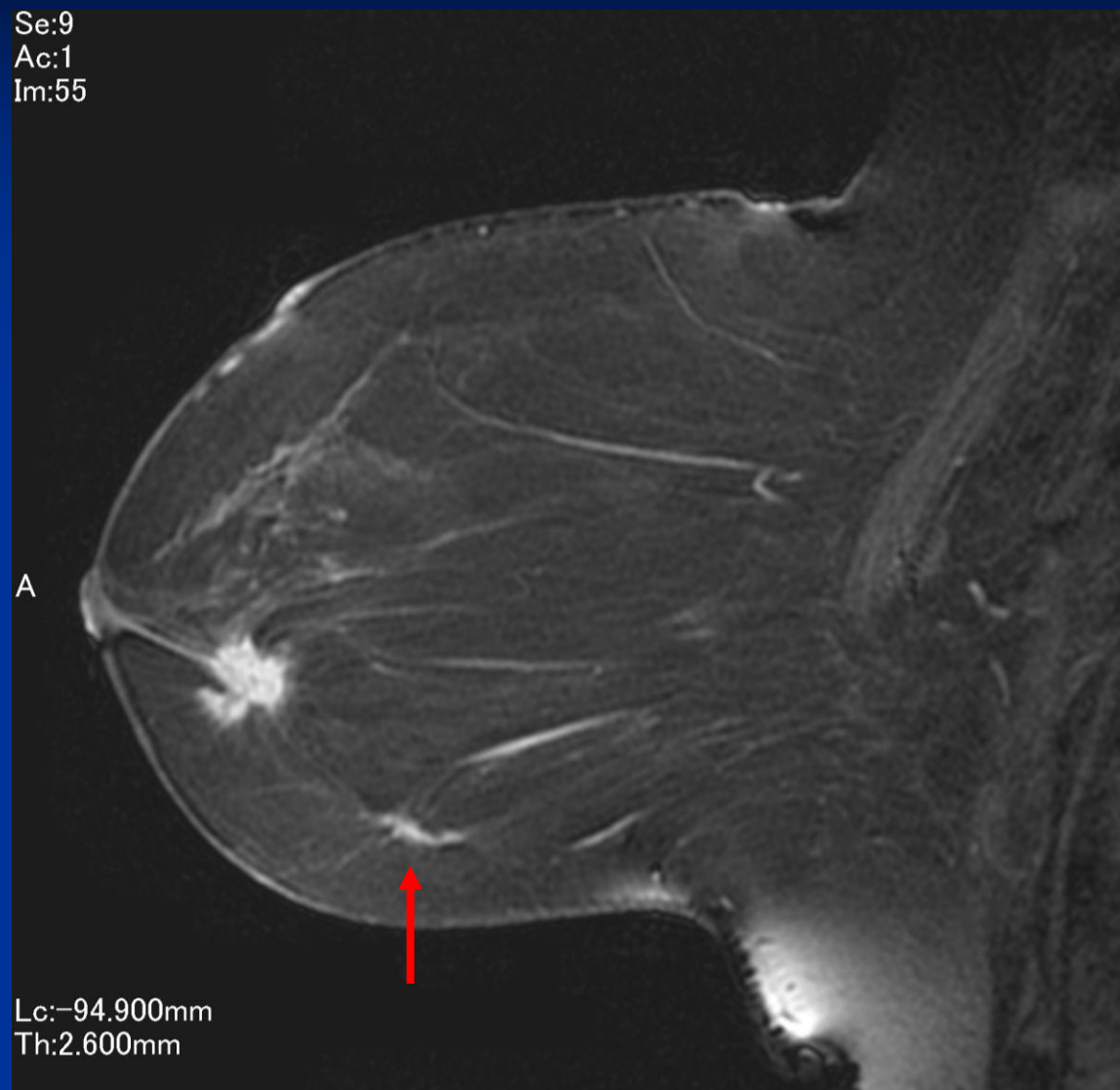

T1W1 Gd+

Class V



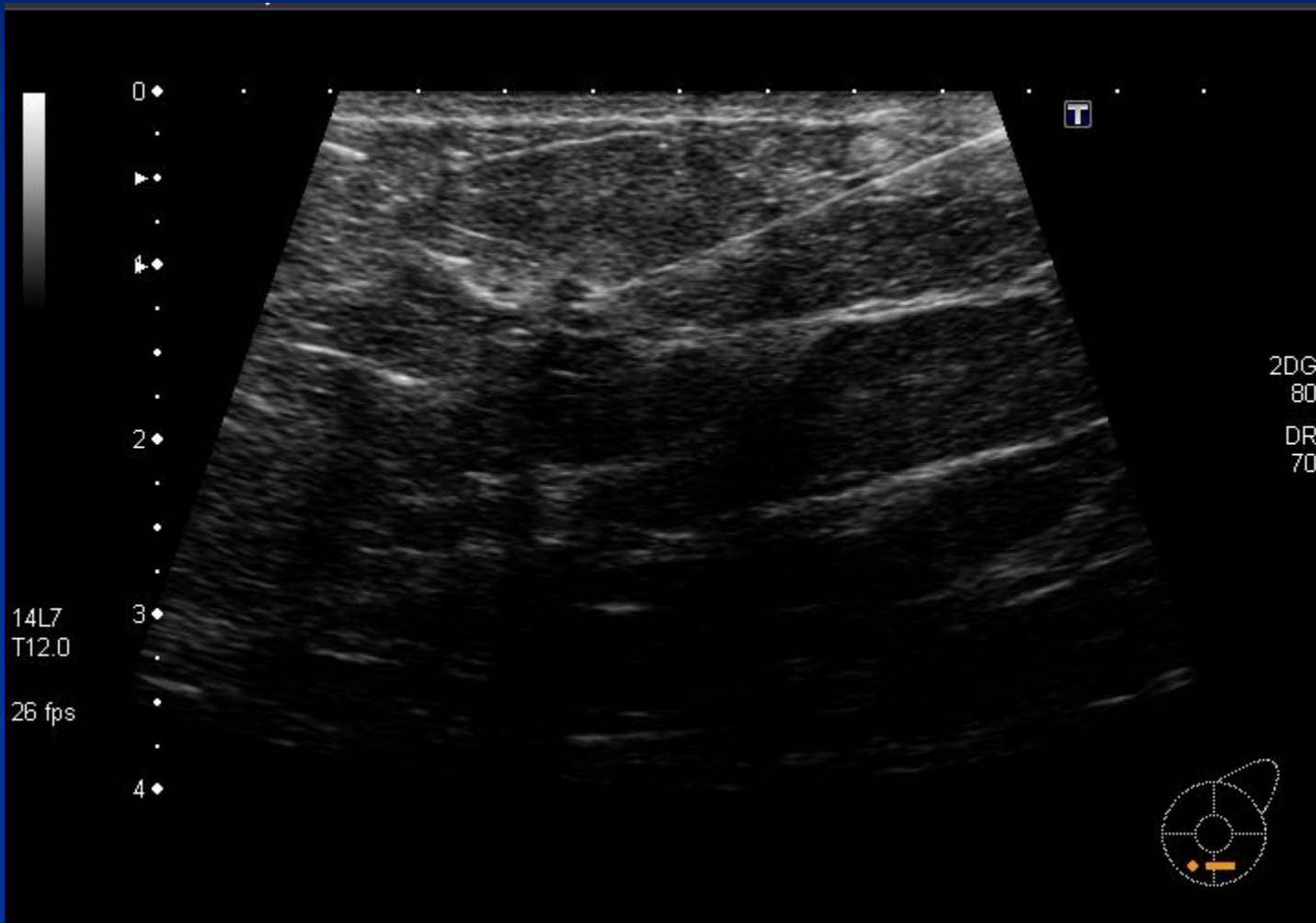

左腋窩転移リンパ節



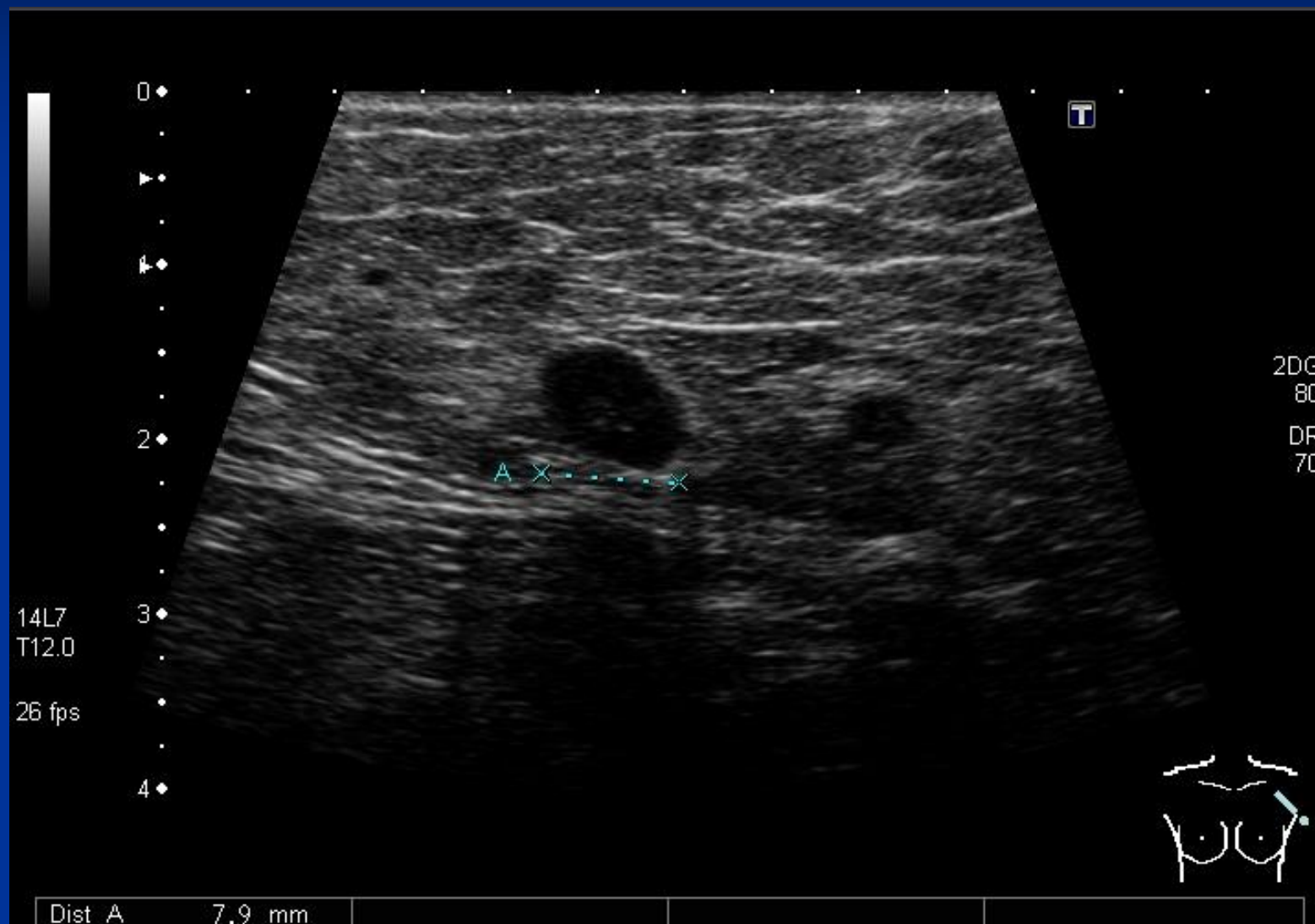

胸部造影CT



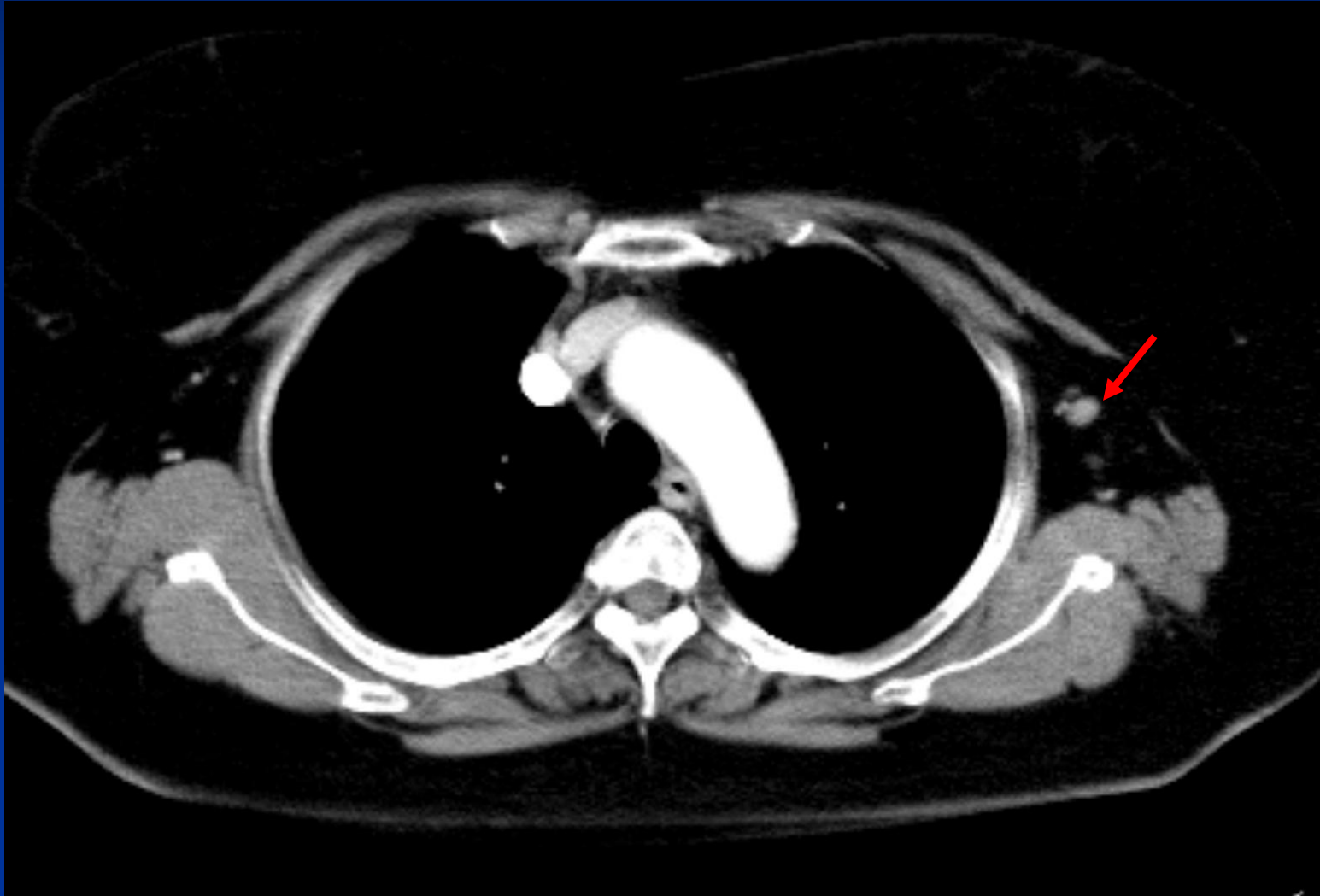

摘出標本



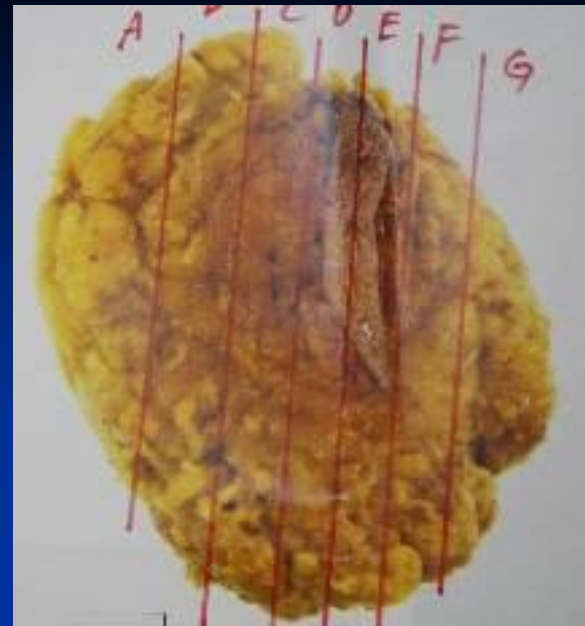

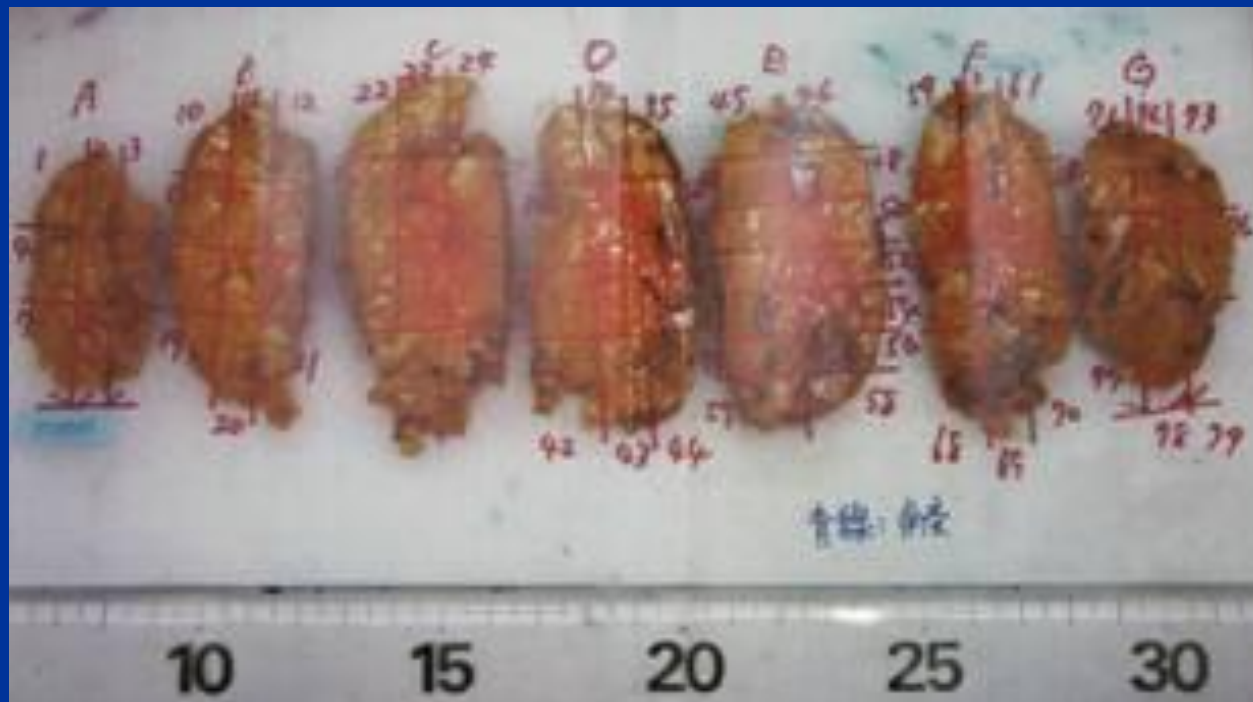

病理診斷

- 浸潤性乳管癌, 硬癌, f, nuclear grade1, ly(+), intraductal spread(+), comedo(+), 斷端(-), n+(9/13), ER 90%, PgR 70%, HER2 (-)